Normal hpa on left, low on right.

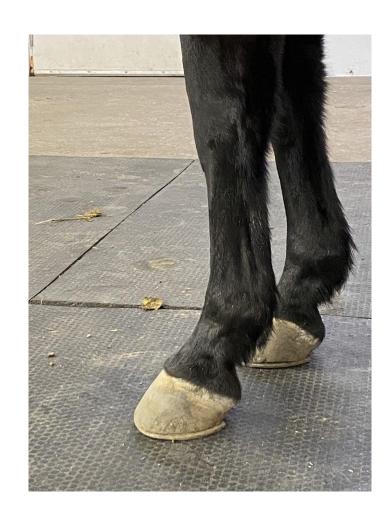

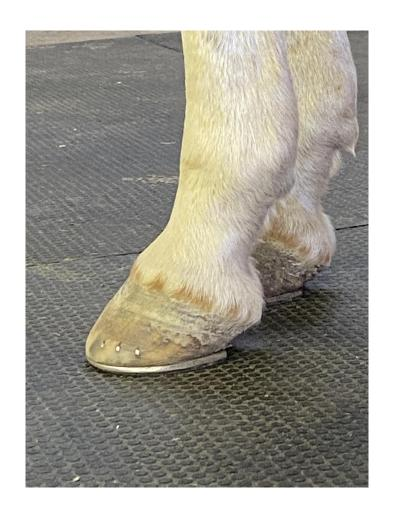

Normal hoof pastern axis



Low hoof pastern axis, steep pastern, low hoof capsule

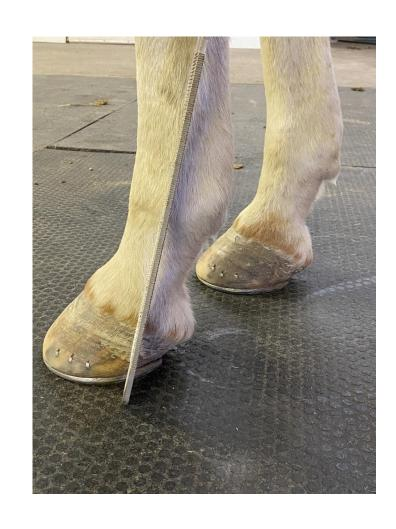



Improved alignment after trim. (before trim on left, after trim on right.

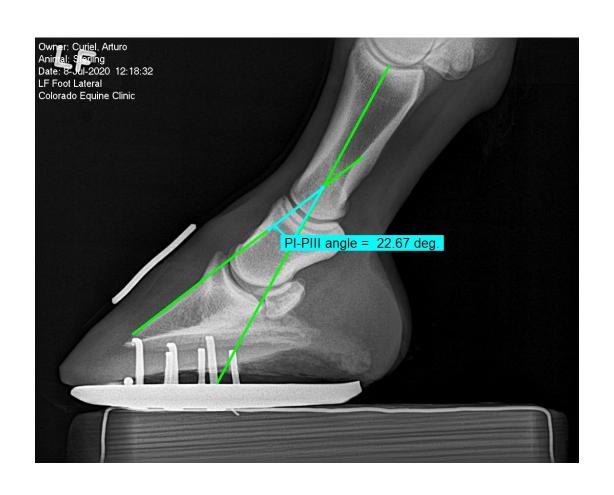

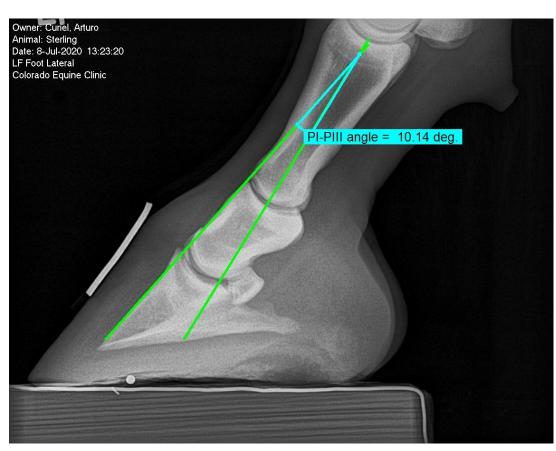

Mass of horse with cannon bone perpendicular



Alignment of mass through pastern bones

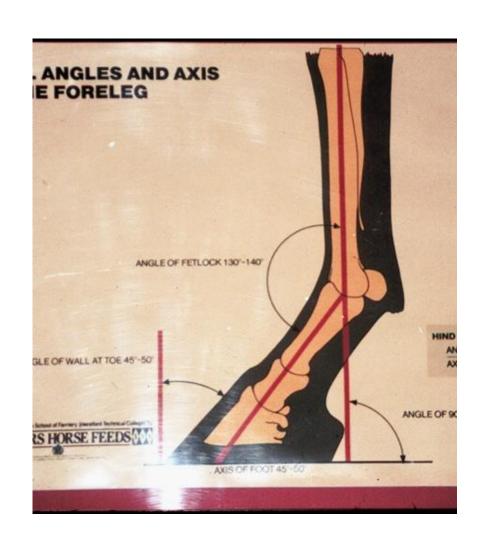

Heel first landing



Hoof capsule symmetry in wild compared to domestic





Biomechanics of natural law - bicycle

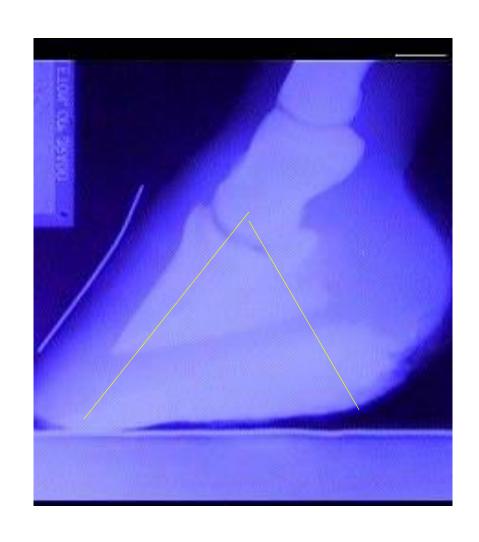

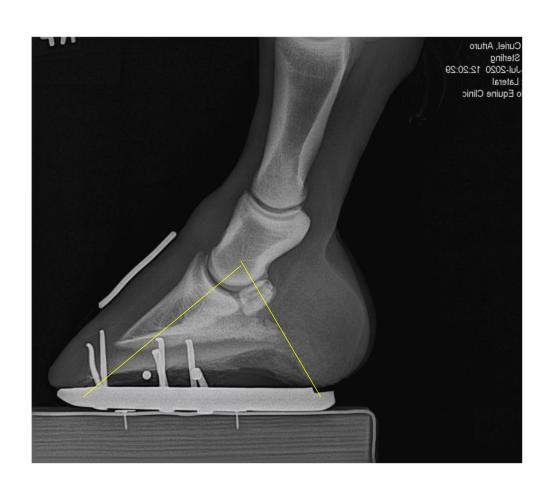

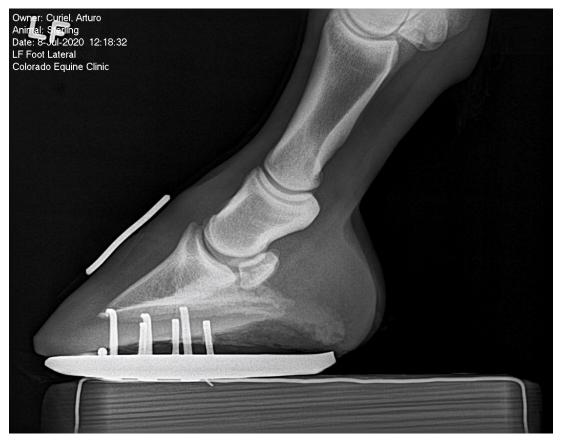

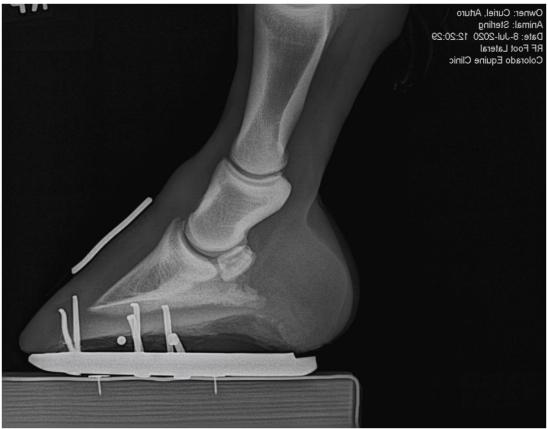

Dr. Page's Suggestions to Horse Owners

- Get lateral radiographs of your horse's feet once a year
- Take a slo-motion video, from the side, of your horse walking on a hard, flat surface, to see if the horse is landing heel first
- Check the symmetry of your horse's feet

• Find out more about Dr. Page's foundation, the International Foundation for Equine Podiatry Research, at...

IFEPR.org